



Persistent fifth aortic arch: a single-center experience, case series

Yuanyuan Liu¹^, Hui Zhang², Jun Ren¹, Aimei Cao¹, Jinghui Guo¹, Bo Liu¹, Min Bao¹, Chunhua Zheng¹

¹Division of Cardiology, the Affiliated Children's Hospital of Capital Institute of Pediatrics, Beijing, China; ²Division of Cardiac Surgery, the Affiliated Children's Hospital of Capital Institute of Pediatrics, Beijing, China

Contributions: (I) Conception and design: C Zheng, M Bao, Y Liu; (II) Administrative support: C Zheng; (III) Provision of study materials or patients: All authors; (IV) Collection and assembly of data: M Bao, Y Liu; (V) Data analysis and interpretation: M Bao, Y Liu; (VI) Manuscript writing: All authors; (VII) Final approval of manuscript: All authors.

Correspondence to: Min Bao, MD, PhD; Chunhua Zheng, MD, PhD. Division of Cardiology, the Affiliated Children's Hospital of Capital Institute of Pediatrics, 2 Yabao Road, Chaoyang District, Beijing 100020, China. Email: baoyimin618@163.com; zhengchunhua3@hotmail.com.

Background: Persistent fifth aortic arch (PFAA) is an extremely rare congenital cardiovascular malformation and there is limited data in the literature. The objective of this study is to enhance our understanding and diagnosis of PFAA from echocardiography and computed tomography angiography (CTA) findings, and to evaluate the application of echocardiography in the diagnosis of PFAA.

Methods: We retrospectively reviewed five cases of PFAA diagnosed from October 2016 to September 2019 at the Affiliated Children's Hospital of Capital Institute of Pediatrics. We described their diagnosis by echocardiography and CTA findings, and medical history.

Results: Five cases of PFAA were identified in the study. Patients aged from 3 to 48 months and weighed from 4 to 12 kg presented different clinical symptoms upon clinical examination. All the patients completed a primary echocardiographic assessment; however, the first two patients were misdiagnosed by echocardiography and was confirmed by supplemental CTA while the other three patients were directly diagnosed by echocardiography. Surgery was necessary for three patients, two of whom accepted and one refused. The other two patients only needed a follow-up assessment, which showed good results.

Conclusions: The clinical manifestation of PFAA in our patient population was atypical, and their diagnosis depended on the use of echocardiography. In the case of uncertainty, the final diagnosis was confirmed by CTA. Although the nomenclature and embryonic origin of PFAA remains controversial, the accurate diagnosis of aortic arch abnormalities and associated malformations are imperative for time-sensitive treatments.

Keywords: Persistent fifth aortic arch (PFAA); echocardiography; computed tomography angiography (CTA); surgery; case series

Submitted Dec 10, 2020. Accepted for publication May 6, 2021.

doi: 10.21037/tp-20-433

View this article at: <http://dx.doi.org/10.21037/tp-20-433>

Introduction

Persistent fifth aortic arch (PFAA) is an extremely rare congenital cardiovascular malformation that is believed to originate from the failed degeneration of the fifth pharyngeal (aortic) arches during embryogenesis. The PFAA

was first identified in animal models by Brown in 1913 (1) and by Huntington in 1919 (2), described as a vascular bypass arising from the ascending aorta and connecting to the descending aorta, distinct from the fourth aortic arch. Subsequently, Van Praagh (3) in 1969 reported and defined the first human case of PFAA, characterized by a double-

^ ORCID: 0000-0001-5506-5360.

Table 1 Patient's information

Cases	Age	Gender	Symptoms at first presentation	Heart murmur	Abnormal blood PG difference	CTA	Surgery
1	7 m	M	Cough, difficulty breathing	4/6	Yes	Yes	Yes
2	8 m	M	Cough, fever, heart murmur	3/6	Yes	Yes	Yes
3	48 m	F	Heart murmur	3/6	Unknown	No	No
4	3 m	M	No	No	No	No	No
5	18 m	F	No	No	No	No	No

M, male; F, female; m, months; PG, pressure grade; CTA, computed tomography angiography.

Table 2 Echocardiography imaging results

Case	PFAA			Associated anomalies	PDA	LVEF	Hemodynamics	Freedom's classification
	Stenosis	Velocity	PG					
1	3 mm	494 cm/s	97 mmHg	PFO 3.3mm	Ligament	40%	Abnormal	Type 1
2	5.5 mm	219 cm/s	20 mmHg	ASD 9.8 mm & 3.6 mm	Ligament	79%	Abnormal	Type 1
3	3.2 mm	404 cm/s	65 mmHg	No	N/A	72%	Abnormal	Type 1
4	5 mm	124 cm/s	5 mmHg	VSD 2 mm	N/A	68%	Normal	Type 1
5	8.5 mm	116 cm/s	5 mmHg	PDA 1.6 mm	Small size	74%	Normal	Type 1

PFAA, persist fifth aortic arch; PG, pressure grade; PDA, patent ductus arteriosus; LVEF, left ventricular ejection fraction; ASD, atrial septal defect; PFO, patent foramen ovale; VSD, ventricular septal defect; N/A, no PDA was found on echocardiograph.

lumen aortic arch. PFAA has been associated with complex cardiac defects (4-7) and to some extent, its presence has been beneficial for hemodynamic stabilization (8). In pediatric cardiology, echocardiography is accessible, easy to operate, and an accurate diagnostic modality, with a reported diagnostic rate as high as 62.5% for PFAA (9). The objective of this article is to improve the understanding and diagnosis of PFAA through a single-center experience by comprehensive echocardiographic evaluation combined with computed tomography angiography (CTA) when necessary. We present the following article in accordance with the AME Case Series reporting checklist (available at <http://dx.doi.org/10.21037/tp-20-433>).

Methods

In this retrospective study, five cases of PFAA were identified and reviewed at the Affiliated Children's Hospital of Capital Institute of Pediatrics from October 2016 to September 2019. Data were collected and analyzed from the medical records, including physical manifestations, comprehensive echocardiographic examinations (Philips IE 33 with a 5-1 probe), CTA assessments, and cardiovascular

surgical reports. This retrospective study was approved by Ethics Committee of Capital Institute of Pediatrics board of No. SHERLLM2021003 whereby individual consent was waived and conducted in accordance with the Declaration of Helsinki (as revised in 2013).

Results

Details of patient information and echocardiographic findings of all five cases are summarized in *Tables 1,2*. There were three males and two females between the age of 3 to 48 months, between the weight of 4 to 12 kg. Three cases (Cases 1, 2 and 3) were first admitted to our center for symptoms such as coughing, fever, breathing difficulty, and heart murmur; whereas two cases (Cases 4 and 5) had no initial symptoms. Case 4 was admitted for a routine health examination while Case 5 was screened for congenital heart disease. The diagnosis of PFAA was initially missed by echocardiography in Cases 1 and 2 but later confirmed by CTA for stenosis of aortic arch. In Cases 3–5, echocardiography using two-dimensional and color Doppler directly diagnosed the presence of PFAA. Based on the Freedman classification (8,10), all five patients in our

retrospective analysis had systemic-to-systemic PFAA (Type 1), and not systemic-to-pulmonary (Type 2), pulmonary-to-systemic (Type 3), or bilateral PFAA (Type 4) (Table 3).

Two cases (Cases 1 and 3) showed interruption of the 4th

Table 3 Freedom classification

Classification	Connection	Association
Type 1	Systemic-to-systemic	Interrupted aortic arch or coarctation of the aorta
Type 2	Systemic-to-pulmonary	Right-sided obstructive lesions
Type 3 (rare)	Pulmonary-to-systemic	Left-sided obstructive lesions
Type 4 (rare)	Bilateral	Bilateral PFAAs of any type

This classification is based on reference (8,10). PFAA, persistent fifth aortic arch.

aortic arch with the presence of a severely stenotic PFAA. Cases 1 had abnormal blood pressure gradient differences between their left upper limb and left lower limb, and an enlarged left heart and reduced ejection fraction (41%). Echocardiography did not distinguish a PFAA but was later confirmed by CTA and underwent cardiovascular surgery. During the procedure, the stenosis PFAA segment was removed and the 5th arch anterior wall was widened by treated-glutaraldehyde autologous pericardium. Thereafter, the whole 5th arch was anastomosed with the descending aorta (Figure 1). This patient had an uneventful recovery. Case 3 was diagnosed by echo and refused for further CTA examination and care, then were lost for follow-up.

Three cases (Cases 2, 4, and 5) had interruption of the 4th aortic arch with a normal presence of PFAA: one combined with a small muscular ventricular septal defect (VSD), one with a small patent ductus arteriosus (PDA), and one with an atrial septal defect (ASD). Cases 2 was initially diagnosed with a large ASD and mild aortic arch stenosis by

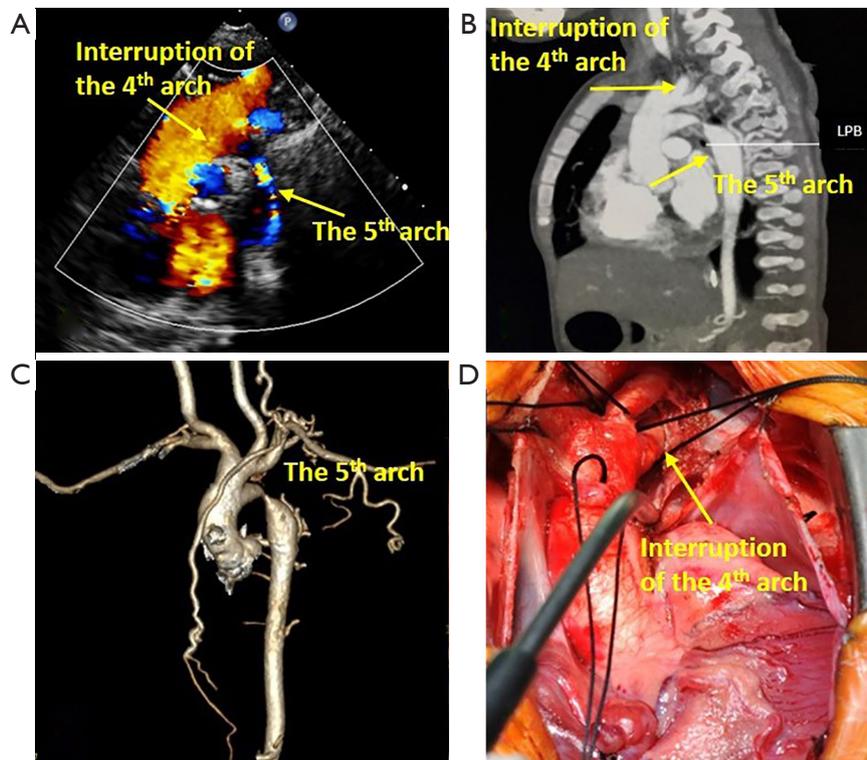

Figure 1 Images of Case 1 in echocardiography, CTA, and surgery. (A) Color Doppler showed the 4th aortic arch unconnected to the descending aorta and stenosis of the 5th aortic arch; (B,C) CTA images demonstrated an interruption 4th aortic arch and a stenotic 5th aortic arch; (D) images in the operation confirmed the structures of the 4th and 5th aortic arch. CTA, computed tomography angiography; LPB, left principal bronchus.

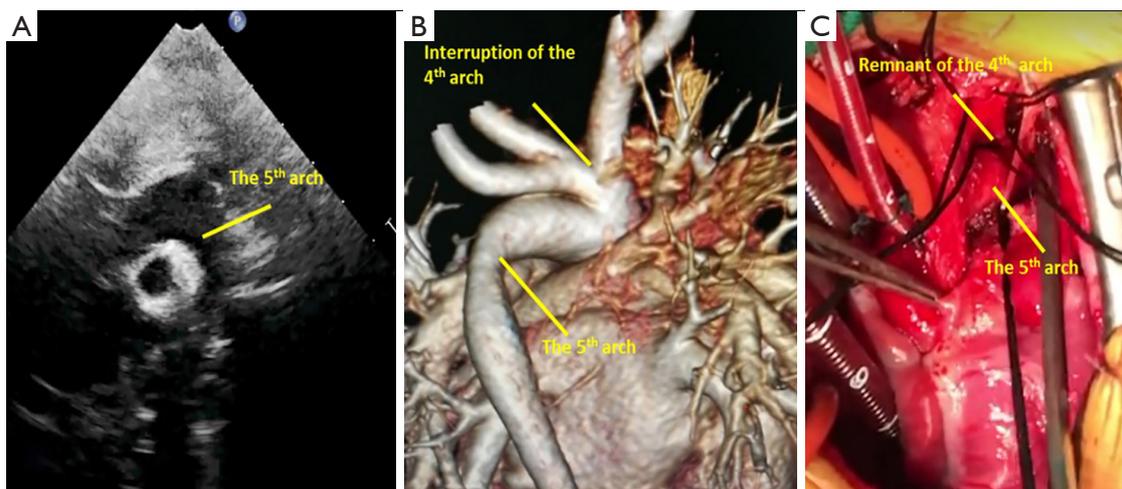

Figure 2 Images of Case 2 in echocardiography, CTA, and surgery. (A) Two-dimension echocardiography showed the shape of the 5th aortic arch; (B) CTA images demonstrated an interruption 4th aortic arch and a stenotic 5th aortic arch; (C) images in the operation showed the remnant of the 4th aortic arch and 5th arch. CTA, computed tomography angiography.

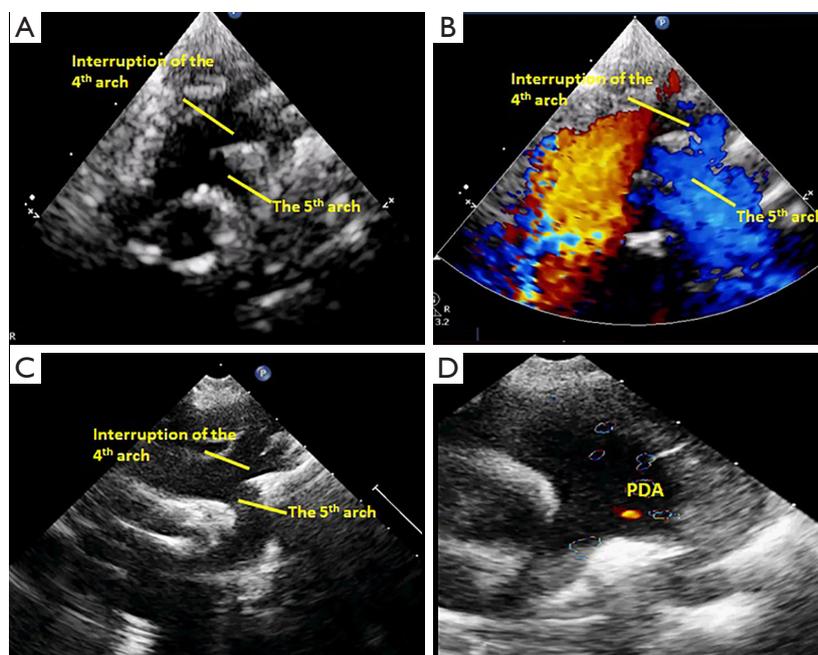

Figure 3 Images of Cases 4 and 5 in echocardiography. (A) Echocardiography demonstrated an interruption 4th aortic arch and unobstructed 5th aortic arch in Case 4; (B,C,D) echocardiography images showed an interruption 4th aortic arch and fluent 5th arch with small size PDA in Case 5. PDA, patent ductus arteriosus.

echocardiography. However, this patient was later diagnosed with a PFAA and coarctation of aortic arch by CTA. Due to the blood pressure differential between the lower and

upper limbs, the patient was scheduled for surgery. During the procedure, remnants of the 4th arch was observed as a ligament which connects the left subclavian artery and

PFAA, meanwhile PDA as another ligament connects the PFAA and pulmonary artery. These two ligaments resulted in a tortuous PFAA. After removing both ligaments and the surrounding connective tissue, the blood pressure gradient equalized between the upper and lower limbs (*Figure 2*). The other two patients did not require surgery and were scheduled for a follow-up assessment (*Figure 3*).

Discussion

The existence of a fifth aortic arch in mammals has been debated for over the past century (2). Typically, vertebrate embryos develop six pairs of pharyngeal (aortic) arch arteries. During the development of the great arteries, the primitive bilateral fifth aortic arches either do not form or degenerate mostly at the 4th week of embryonic life (11). If one or both of the fifth aortic arches persist in the process of arterial loop formation, it can emerge as a PFAA (12). In 1969, Van Praagh reported the first human PFAA case with a double-lumen aortic arch (3), and Gerlis supported the existence of a pair of fifth arch arteries in human embryos at a prevalence of 0.3% from post-mortem specimen examinations (13). Subsequently, the PFAA was classified into four types based on anatomical and physiological characteristics by Freedom *et al.*, including system-to-system (Type 1), system-to-pulmonary (Type 2), pulmonary-to-system (Type 3), and bilateral (Type 4) (*Table 3*) (10). Based on the Freedman classification, all 5 patients in our study had Type 1 systemic-to-systemic PFAA with interrupted 4th aortic arch. In 2016, Gupta raised a new concept about the PFAA based on a murine model, which was an extra-pericardial vessel arising from the ascending aorta proximal to the brachiocephalic artery origin, and terminating either on the dorsal aorta or on the pulmonary arteries via the PDA (14). According to Gupta's definition, the incidence of PFAA would be extremely rare, and it is categorized as collateral channels because it should have a larger PDA connecting with PFAA (15). Whereas in our study, only one case had a narrow PDA.

In our study, two patients had a severely stenotic PFAA. In the case of severe stenosis, the lower limbs had decreased blood flow and pressure, resulting in a larger blood pressure gradient difference between the upper and lower extremities upon physical examination. Furthermore, the increased left ventricular afterload caused by PFAA stenosis contributed to the manifestation of congestive heart failure (16).

In two other patients, the PFAA and descending aorta

did not have any significant signs of stenosis, abnormal hemodynamics, nor clinical symptoms. These cases did not require any surgical procedure and were scheduled for a follow-up assessment. Therefore, timely diagnosis and characterization of the PFAA are important for surgical and treatment strategies because of the associated narrowing of the aortic arch and related symptoms in these cases.

The PFAA has been previously diagnosed directly by the use of echocardiography (17). Echocardiography can display the exquisite anatomy of the aortic arch, and the suprasternal notch view is the most useful as it can show the whole aortic arch in the para-sagittal plane (18). Additionally, scanning the whole aortic arch in the suprasternal notch view is also very beneficial to understand the spatial relationship between the 5th aortic arch and the branches of the aortic arch (4th left aortic artery). In two of our cases, the patients had a blood pressure differential between upper and lower limbs. We only focused on the stenosis of the aortic arch but ignored other potential conjunction. Therefore, we were limited to identify the descending aorta stenosis other than PFAA. Therefore, we believe careful scanning of the whole aortic arch and the origin of the branches is significant for improving the accuracy of a PFAA diagnosis. It is necessary to pay special attention to the abnormal shape of the aortic arch or accelerated blood flow in the suprasternal long-axis view. Echocardiography can provide the earliest detection of the 5th aortic arch and other lesions. In patients with a stenotic PFAA, further CTA examination is suggested to get a detailed picture of the aortic arch in preparation for surgery. Magnetic resonance imaging and CTA are generally considered the preferred imaging modality to accurately display the anatomical relationships between the major vasculature and surrounding vessels (19). For patients diagnosed with a normal PFAA without any other severe congenital heart disease, then only a follow-up assessment is required. Surgery or CTA examination are not necessary. We believe that surgical intervention is recommended for children with a stenotic descending aorta, and echocardiography can evaluate the surgical outcomes and postoperative follow-up. This paper focuses on presenting data, stating result and reaching a conclusion accordingly.

Conclusions

Our understanding of the origins of the embryological derivation of the so-called "persistent fifth aortic arch" in

humans remains controversial, but continues to improve with increasing evidence in the literature. It is necessary to accurately diagnose the abnormal structures of the aortic arch and associated abnormalities to ensure the most suitable strategy for treatment and management.

Acknowledgments

We would like to thank Fu-Tsuen Lee for his help in polishing our paper.

Funding: None.

Footnote

Reporting Checklist: The authors have completed the AME Case Series reporting checklist. Available at <http://dx.doi.org/10.21037/tp-20-433>

Data Sharing Statement: Available at <http://dx.doi.org/10.21037/tp-20-433>

Peer Review File: Available at <http://dx.doi.org/10.21037/tp-20-433>

Conflicts of Interest: All authors have completed the ICMJE uniform disclosure form (available at <http://dx.doi.org/10.21037/tp-20-433>). The authors have no conflicts of interest to declare.

Ethical Statement: The authors are accountable for all aspects of the work in ensuring that questions related to the accuracy or integrity of any part of the work are appropriately investigated and resolved. The study was conducted in accordance with the Declaration of Helsinki (as revised in 2013). The study was approved by Ethics Committee of Capital Institute of Pediatrics board of No. SHERLLM2021003 and individual consent for this retrospective analysis was waived.

Open Access Statement: This is an Open Access article distributed in accordance with the Creative Commons Attribution-NonCommercial-NoDerivs 4.0 International License (CC BY-NC-ND 4.0), which permits the non-commercial replication and distribution of the article with the strict proviso that no changes or edits are made and the original work is properly cited (including links to both the formal publication through the relevant DOI and the

license). See: <https://creativecommons.org/licenses/by-nc-nd/4.0/>.

References

1. Brown AJ. The development of the pulmonary vein in the domestic cat. *The Anatomical Record* 1913;7:299-330.
2. Huntington GS. The morphology of the pulmonary artery in the mammalia. *The Anatomical Record* 1919;17:164-201.
3. Van Praagh R, Van Praagh S. Persistent fifth arterial arch in man. Congenital double-lumen aortic arch. *Am J Cardiol* 1969;24:279-82.
4. Furtado AD, Manohar SR, Pradhan SK, et al. Persistent left fifth aortic arch with pentalogy of Fallot. *Thorac Cardiovasc Surg* 2012;60:233-5.
5. Tang X, Wang L, Wu Q, et al. Persistent fifth aortic arch with interrupted aortic arch. *J Card Surg* 2015;30:284-7.
6. Wei X, Wang F, Cao R, et al. True bovine aortic arch combined with coarctation of persistent fifth aortic arch in a child. *Eur Heart J Cardiovasc Imaging* 2019;20:837.
7. Tamayo-Espinosa T, Erdmenger-Orellana J, Becerra-Becerra R, et al. Persistent fifth aortic arch with patent ductus arteriosus. *Arch Cardiol Mex* 2015;85:161-3.
8. Lloyd DFA, Ho SY, Pushparajah K, et al. Persistent fifth aortic arch: the "great pretender" in clinical practice. *Cardiol Young* 2018;28:175-81.
9. Yang H, Zhu X, Wu C, et al. Assessment of persistent fifth aortic arch by echocardiography and computed tomography angiography. *Medicine (Baltimore)* 2020;99:e19297.
10. Freedom RM, Yoo SJ, Mikailian H, et al. The natural and modified history of congenital heart disease. New York: John Wiley & Sons, 2008.
11. Blake HA, Manion WC. Thoracic arterial arch anomalies. *Circulation* 1962;26:251-65.
12. Hanneman K, Newman B, Chan F. Congenital variants and anomalies of the aortic arch. *Radiographics* 2017;37:32-51.
13. Gerlis LM, Dickinson DF, Wilson N, et al. Persistent fifth aortic arch. A report of two new cases and a review of the literature. *Int J Cardiol* 1987;16:185-92.
14. Gupta SK, Gulati GS, Anderson RH. Clarifying the anatomy of the fifth arch artery. *Ann Pediatr Cardiol* 2016;9:62-7.
15. Gupta SK, Bamforth SD, Anderson RH. How frequent is the fifth arch artery? *Cardiol Young* 2015;25:628-46.

16. Kato N, Tachibana T, Asai H, et al. Persistent fifth aortic arch with left ventricular dysfunction and left bronchial obstruction. *Ann Thorac Surg* 2020;110:e361-3.
17. Camarda JA, Russell DS, Frommelt M. Persistent fifth aortic arch: echocardiographic diagnosis of a persistent fifth aortic arch. *Echocardiography* 2011;28:E44-5.
18. Bernheimer J, Friedberg M, Chan F, et al. Echocardiographic diagnosis of persistent fifth aortic arch. *Echocardiography* 2007;24:258-62.
19. Kim SH, Choi ES, Cho S, et al. Persistent fifth aortic arch with coarctation. *Korean J Thorac Cardiovasc Surg* 2016;49:39-41.

Cite this article as: Liu Y, Zhang H, Ren J, Cao A, Guo J, Liu B, Bao M, Zheng C. Persistent fifth aortic arch: a single-center experience, case series. *Transl Pediatr* 2021;10(6):1566-1572. doi: 10.21037/tp-20-433